



*Fig. 4 Reducing the “working length” of the bridge plate by restoring the far cortex by lag technique.*



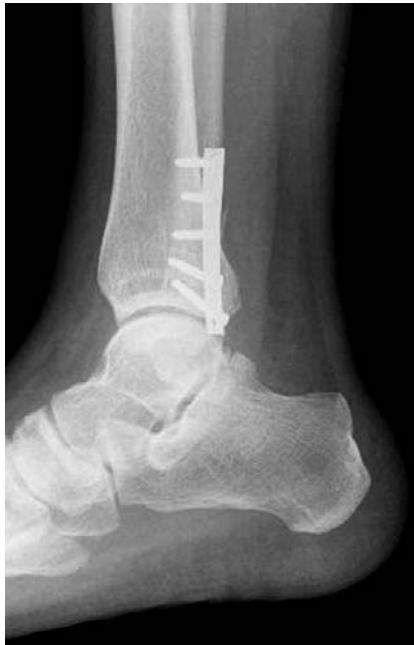

*Fig. 5 Primary bone healing using an antiglide plating technique.*



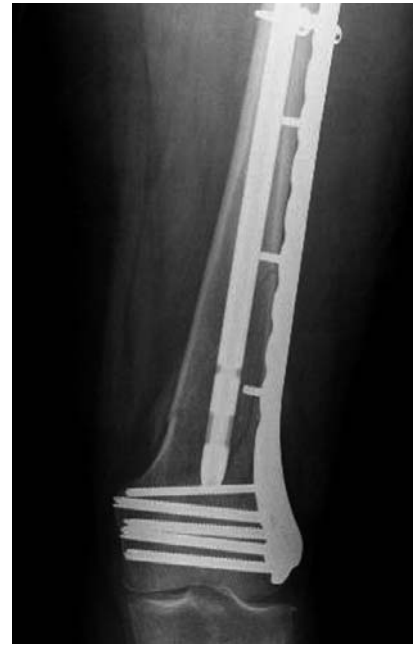

*Fig. 6 Using hybrid fixation that combines conventional and locking screws, plugs, and cable to treat a distal femur fracture.*