

*Radiographs courtesy of Douglas W. Lundy, MD*



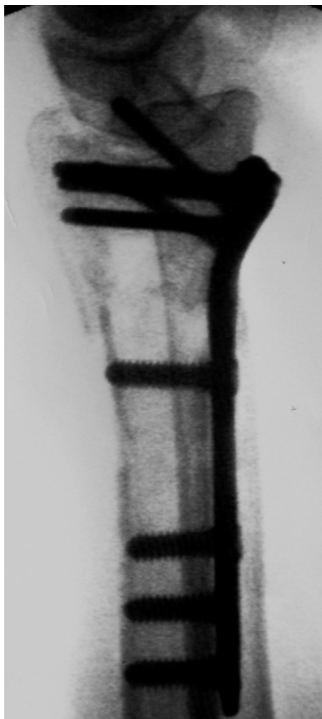

*Fig. 3 Final radiograph showing reduction of fracture and joint surface, with restoration of length, tilt, and joint surface.*